Autonomic Nervous System



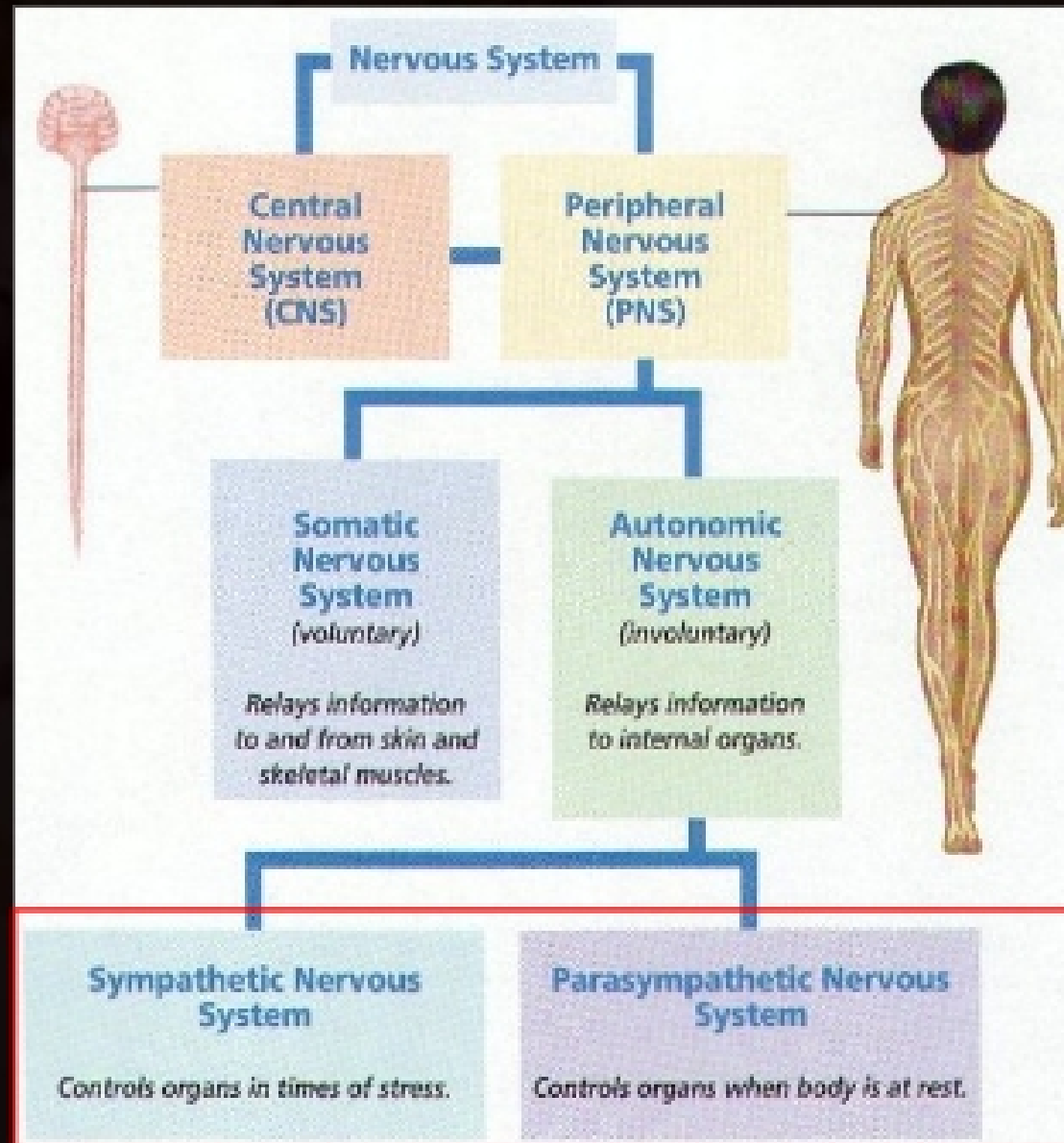

Autonomic Nervous System

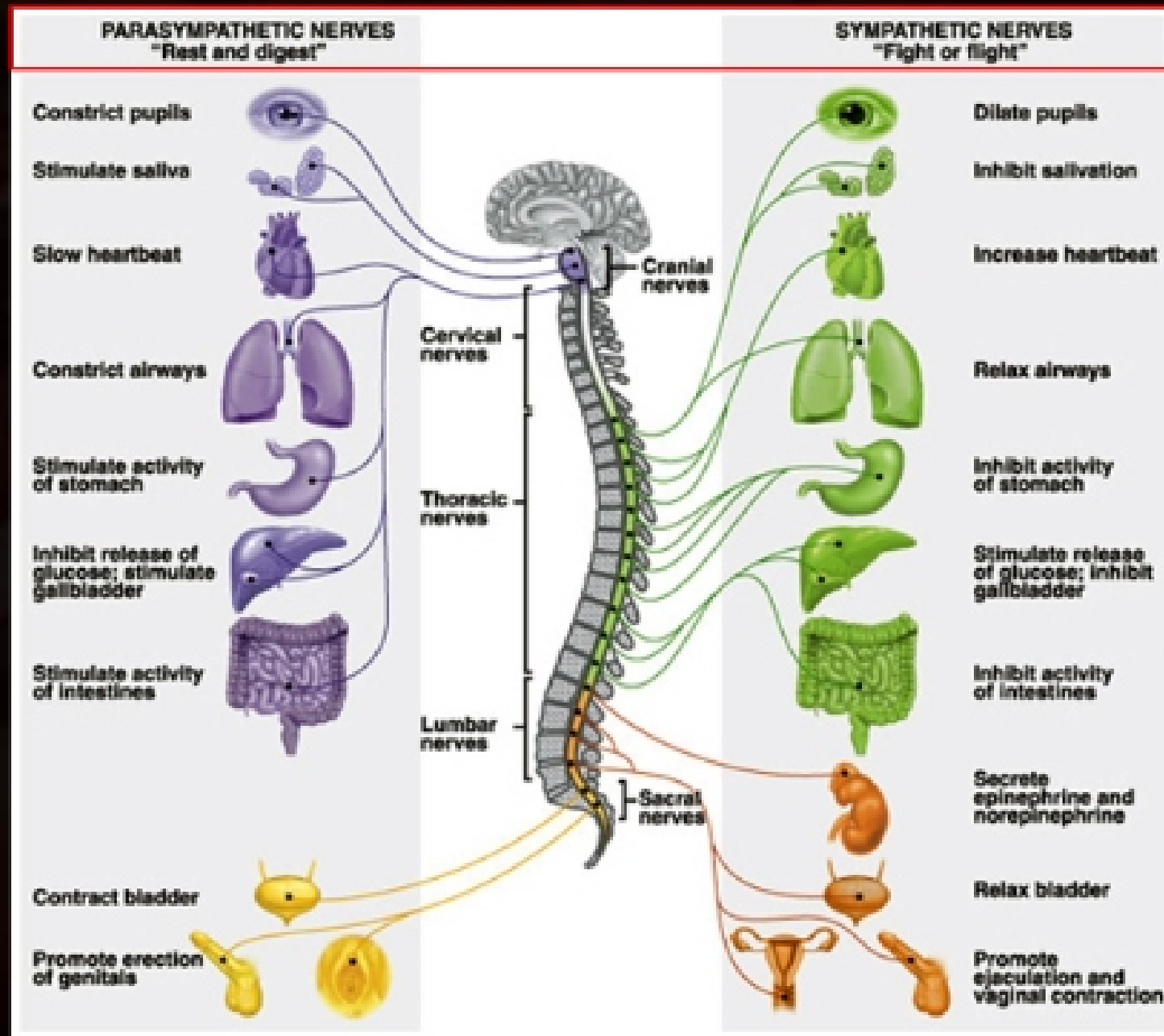

Autonomic Nervous System

- **Ganglia** close to the innervated organs

- Myelinated axons

- **Note:** Somatic nervous system has no ganglia!



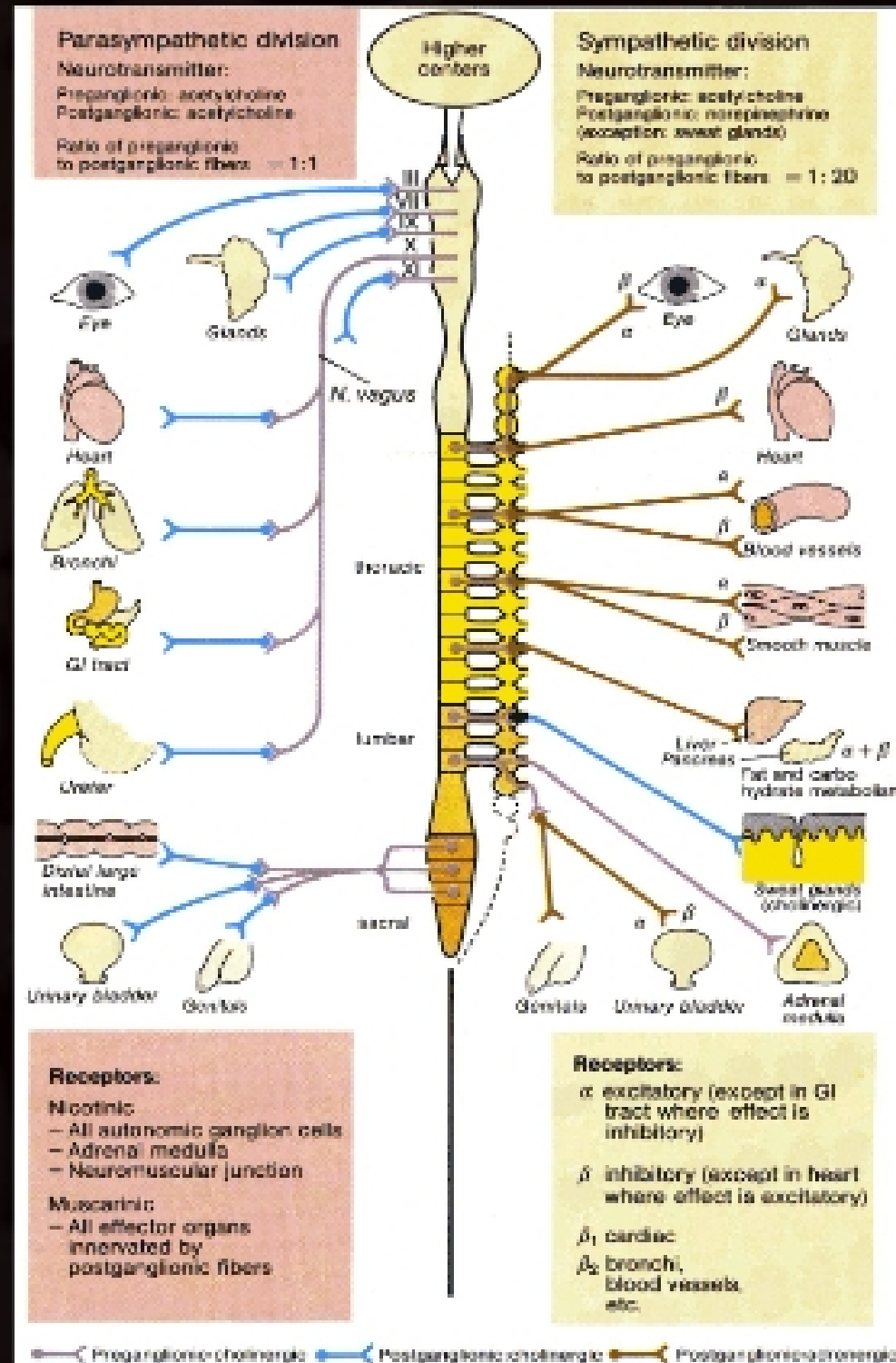

- **Ganglia** close to the spinal column

- Preganglionic axons are myelinated; postganglionic axons are unmyelinated